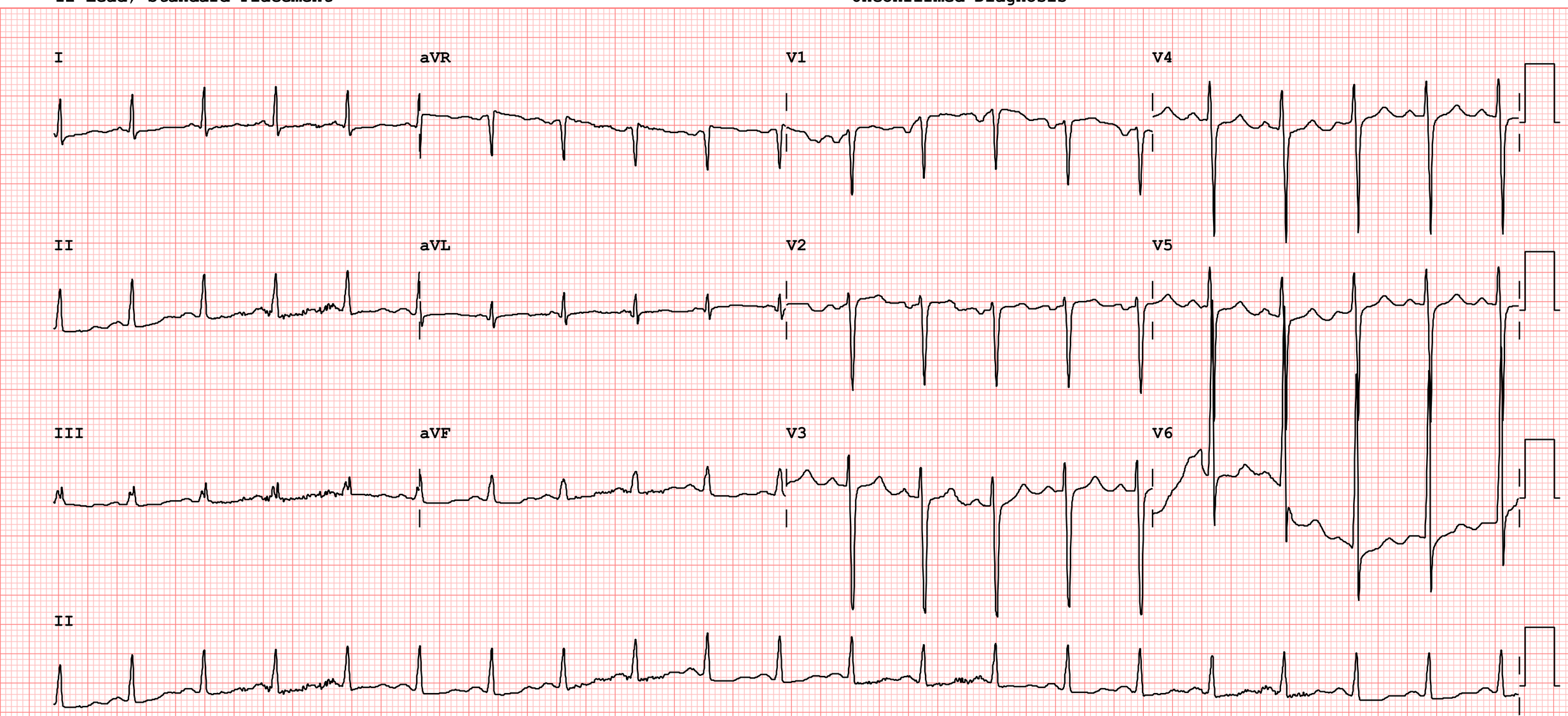
AIRKONDA SADAIAH 18/05/2024 12:33:26

56 Years Male SRINIVASA HEART CENTRE,HNK,WGL.

Rate	122	. SINUS TACHYCARDIA.....rate> 99
RR	492	. LEFT ATRIAL ENLARGEMENT.....P, P'>60mS, <-0.15mV V1
PR	141	. ABNORMAL R-WAVE PROGRESSION, LATE TRANSITION.....QRS area<0 in V5/V6
QRSD	94	. LEFT VENTRICULAR HYPERTROPHY.....multiple voltage criteria
QT	305	. BORDERLINE T ABNORMALITIES, INFERIOR LEADS.....T flat/neg, II III aVF
QTcB	435	. BASELINE WANDER IN LEAD(S) V1,V6
QTcF	386	
--AXIS--		
P	49	
QRS	58	
T	-73	

- ABNORMAL ECG -

12 Lead; Standard Placement Unconfirmed Diagnosis



Device: Speed: 25 mm/sec Limb: 10 mm/mV Chest: 10.0 mm/mV F 60~ 0.15-150 Hz 100B CL P?